SCIENTIFIC CORRESPONDENCE

Intravitreal triamcinolone in subfoveal recurrence of choroidal neovascularisation after laser treatment in macular degeneration

N T Ranson, R P Danis, T A Ciulla, L Pratt

Br J Ophthalmol 2002;86:527-529



At this time, laser photocoagulation is the only treatment that has proved to be effective for extrafoveal well delineated (type 1) choroidal neovascular membranes (CNVM).¹ Unfortunately, recurrence of the CNVM is common and recurrent subfoveal CNVM results in significant deterioration of acuity.¹ Repeat laser treatment of the subfoveal lesion has been associated with somewhat better visual outcome.²

Triamcinolone acetonide (TAAC) is a relatively insoluble steroid that has been used for decades in the treatment of ocular inflammation by peribulbar or sub-Tenon's injection. The toxicity and pharmacokinetics of intravitreal TAAC injection have been investigated in animal models. The duration of visible intravitreal crystalline TAAC is about 2 months, presumably giving an extended period of time for its actions to occur in tissues adjacent to the vitreous cavity.³

The mechanism by which steroids inhibit fibrovascular proliferation is potentially multifactorial. Corticosteroids are known to inhibit cell mediated inflammation as well as leucocyte adhesion and extravasation, each of which are observed factors in the pathogenesis of age related macular degeneration (AMD).⁴ TAAC also affects vascular endothelial-cell extracellular matrix turnover⁵ and retinal pigment epithelium responses which may include increased blood-retinal barrier function and downregulation of the VEGF gene.⁶ All processes are possible contributors to the neovascular process involved

in exudative macular degeneration (EAMD) that could be inhibited by corticosteroid use.

Penfold *et al*⁷ and Challa *et al*⁸ have reported on a small uncontrolled clinical trial of TAAC in previously untreated EAMD. Intravitreal TAAC injection appeared to be well tolerated, with a favourable effect on the course of the disease over an 18 month period. We conducted a small, randomised trial of intravitreal TAAC injection as primary treatment in subfoveal CNVM⁹ and also obtained favourable short term visual acuity results.

In this uncontrolled consecutive case series, patients with subfoveal recurrent CNVM after laser photocoagulation for EAMD were treated with intravitreal TAAC and followed for 1 year after treatment.

METHODS

A consecutive series of 14 eyes of 13 patients were treated with intravitreal TAAC injection after subfoveal recurrence of neovascularisation after laser treatment of extrafoveal CNVM in EAMD. All eyes had one or more photocoagulation sessions with krypton laser treatment in Macular Photocoagulation Study fashion for well delineated extrafoveal CNVM,¹² as determined by clinical examination and fluorescein angiography. Failure of laser treatment or recurrence after initial improvement was heralded in each case by increased subretinal fluid, blood and/or fibrosis, as well as typical evidence by fluorescein angiography. Patients were offered TAAC injection when recurrences were subfoveal and further laser was refused.

After informed consent, patients were given several drops of topical oxybuprocaine (proparacaine), followed by a drop of 3% betadine. The patient was slightly reclined in the examining chair and asked to gaze upward. Stabilising the lids with the non-dominant hand, the injection was performed using a 27 gauge needle on a 1 ml syringe. The injection consisted of 0.1 ml of a commercially available suspension of triamcinolone acetonide (Kenalog 40 mg/ml, Apoteco) and the needle penetrated through the 6-00 pars plana (approximately 4 mm from the limbus). The needle was introduced only 2-3 mm into the eye in an effort to keep the suspension in the inferior vitreous region, out of the visual axis. After slow injection (3 or 4 seconds), the fundus was then visualised by slit lamp biomicroscopy until retinal circulation was re-established. Patients were asked to return for weekly assessment of intraocular pressure for at least the first 4 weeks after injection and were treated with topical antiglaucoma medications if the IOP became elevated over 25 mm Hg.

Visual acuity was measured, best corrected, on a front lit Bailey-Lovie chart at 10 feet at 3 month intervals. The presence of cataract was noted by slit lamp examination and graded according to the Age-Related Eye Disease Study protocol. A progression of one unit of the lens grade for nuclear sclerosis, cortical cataract, or posterior subcapsular change was considered significant. All but three eyes were followed for 1 year

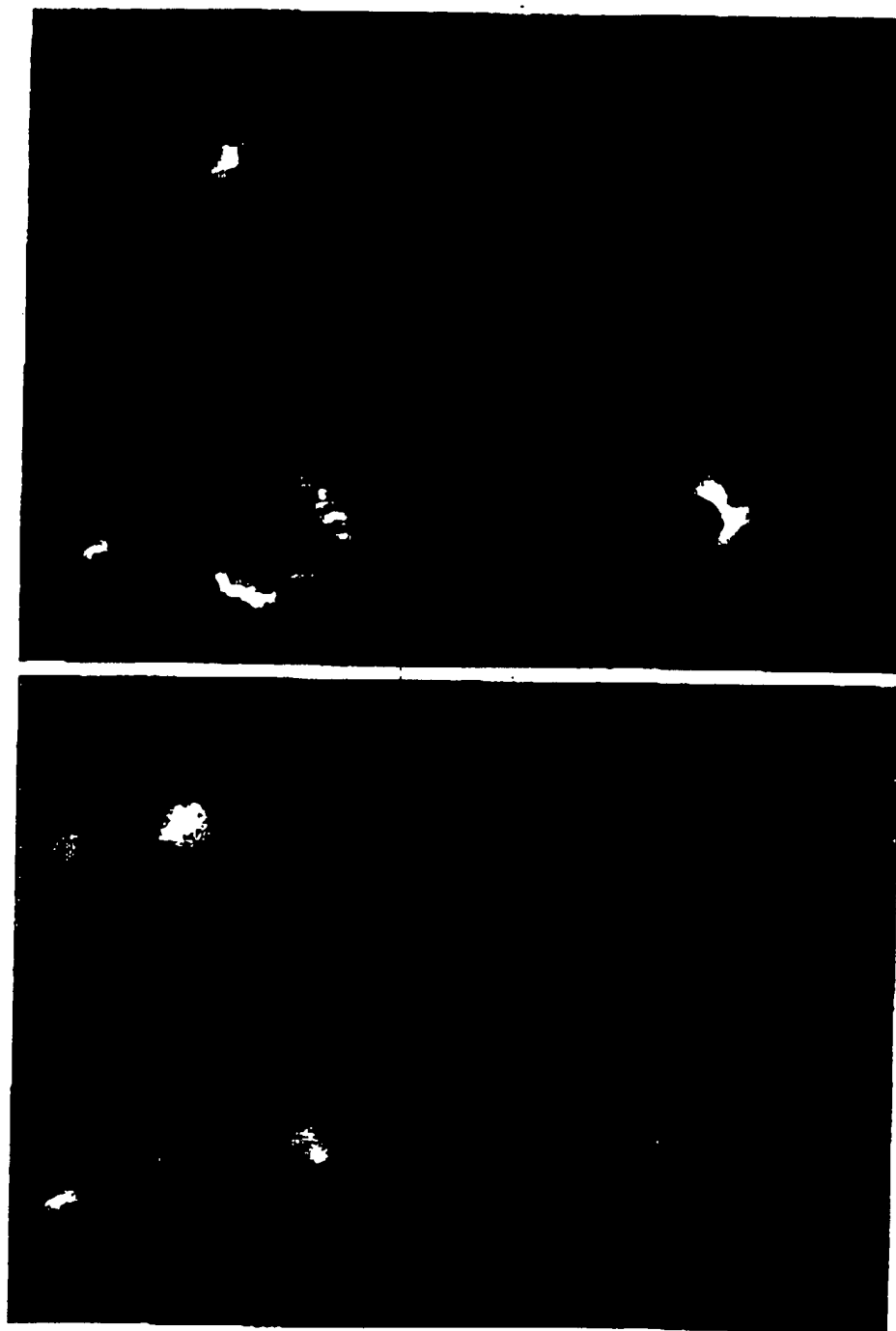

Figure 1 (A) Baseline photograph and angiography of patient 1. Shown are the black and white fundus image, and early, mid, and late phases of the fluorescein angiogram. The laser scar is superonasal to the fovea and a large distinct neovascular membrane has extended through the foveal region. Visual acuity is 10/200. (B) At 6 months post-treatment with intravitreal triamcinolone, vision remains 10/200 and the photographic and angiographic images are similar to baseline.

post-injection and one case was lost to follow up at only 6 months. The logMAR visual acuity equivalent was calculated and used for analysis (Table 1). The acuity was compared to MPS data for visual acuity in recurrent CNVM.²

RESULTS

The baseline pre-injection logMAR visual acuity averaged 0.94 (20/180 Snellen equivalent) and the mean final acuity was 1.00 (20/200) (Table 1). At 1 year, eight of 11 eyes were within 0.2 log units (approximately two lines of acuity) from baseline and one eye lost more than six lines of acuity. Of the eight phakic eyes, none had clinically significant progression of lens opacity. Three

of 14 eyes required topical aqueous suppressants for mild elevation of intraocular pressure (in the 25 mm Hg range). In general, triamcinolone treated patients tended to demonstrate stability of vision and the neovascular lesion (Fig 1).

DISCUSSION

Within 2 years of laser treatment, 52% of extrafoveal CNVMs due to AMD will recur, usually on the foveal side of the laser scar.¹ Recurrence generally results in worse vision, with a mean acuity of 20/40 in those eyes without recurrence compared to a mean acuity of 20/125 in those eyes with recurrence at 1 year.

Table 1. Baseline characteristics of the study population

Characteristic	Study population (n=20)	MPS observation group (n=20)
Mean age (years)	70.2	70.1
Gender (M/F)	12/8	12/8
Mean baseline visual acuity (logMAR)	0.25	0.25
Mean baseline intraocular pressure (mmHg)	15.5	15.5
Mean baseline choroidal thickness (µm)	250	250
Mean baseline retinal thickness (µm)	250	250
Mean baseline central macular thickness (µm)	250	250
Mean baseline foveal thickness (µm)	250	250
Mean baseline foveal volume (µm³)	250	250
Mean baseline foveal area (µm²)	250	250
Mean baseline foveal perimeter (µm)	250	250
Mean baseline foveal diameter (µm)	250	250
Mean baseline foveal width (µm)	250	250
Mean baseline foveal height (µm)	250	250
Mean baseline foveal depth (µm)	250	250
Mean baseline foveal area ratio	250	250
Mean baseline foveal volume ratio	250	250
Mean baseline foveal perimeter ratio	250	250
Mean baseline foveal diameter ratio	250	250
Mean baseline foveal width ratio	250	250
Mean baseline foveal height ratio	250	250
Mean baseline foveal depth ratio	250	250
Mean baseline foveal area ratio	250	250
Mean baseline foveal volume ratio	250	250
Mean baseline foveal perimeter ratio	250	250
Mean baseline foveal diameter ratio	250	250
Mean baseline foveal width ratio	250	250
Mean baseline foveal height ratio	250	250
Mean baseline foveal depth ratio	250	250

The present study is a consecutive case series and the results can only be considered suggestive. However, since the inclusion criteria for patients from the subfoveal recurrence arm of the MPS study were similar and the visual acuity measurements were standardised and similar between studies, it is of interest to compare visual outcome in these triamcinolone treated eyes with the MPS cohort receiving repeat photocoagulation for subfoveal recurrence.

The follow up MPS study randomised eyes with recurrent subfoveal CNVM post laser to subfoveal laser treatment or observation.¹ Eyes receiving laser had an early abrupt decrease in mean acuity, from 20/125 at baseline to 20/250 at 3 months, but mean acuity was stable thereafter through 24 months of follow up. MPS observation group eyes had better mean acuity at 3 months (20/200), but by 1 year had acuity worse than the laser treated group (about 20/320) and this was grossly stable through the 24 months of follow up. The baseline acuity in the current study was slightly worse than in the MPS cohort (20/180), but the final acuity at 1 year was similar to laser photocoagulated subfoveal recurrences (20/260) and better than in the MPS observation group.

This series suggests that intravitreal TAAC may be an alternative treatment for patients with subfoveal recurrence after laser photocoagulation of extrafoveal CNVM in AMD for those patients refusing further laser treatment. Advantages include ease of administration and avoidance of early persistent vision loss associated with photocoagulation of the foveal region. Patients receiving this treatment must have careful follow up for possible steroid induced IOP increases, seen in about 30% of patients in previous reports.¹⁰ This is an incidence consistent with topical, systemic, or sub-Tenon injection steroid use.¹¹

Further randomised studies will be necessary to determine whether TAAC injection has a role as a first line treatment for subfoveal recurrence, how it compares with other emerging and investigative treatments of CNVM that have not yet been tested in such patients (such as photodynamic therapy, transpupillary thermotherapy, radiation therapy, and use of

other antiangiogenic agents), or whether it has value as an adjuvant agent in combination with another investigational therapy.

ACKNOWLEDGEMENTS

Supported in part by an unrestricted grant from Research to Prevent Blindness, New York, USA.

No proprietary interest by any author.

Authors' affiliations

N T Ranson, R P Davis, T A Challa, I Pratt, Department of Ophthalmology, Indiana University School of Medicine, 702 Rotary Circle, Indianapolis, IN 46202, USA

Correspondence to: Dr Davis; rdavis@iupui.edu

Accepted for publication 5 October 2001

REFERENCES

- 1 Macular Photocoagulation Study. Recurrent choroidal neovascularization after argon laser photocoagulation for neovascular maculopathy. *Arch Ophthalmol* 1984;104:503-12.
- 2 Macular Photocoagulation Study. Laser photocoagulation of subfoveal recurrent neovascular lesions in age-related macular degeneration; results of a randomized clinical trial. *Arch Ophthalmol* 1991;109:1232-41.
- 3 Jonas JB, Mayler JK, Pando-Jones S. Intravitreal injection of crystalline conise as adjunctive treatment of proliferative vitreoretinopathy. *Br J Ophthalmol* 2000;84:1064-7.
- 4 Pierfold PL, Wen L, Madigan MC, et al. Triamcinolone acetonide modulates permeability and intercellular adhesion molecule-1 (ICAM-1) expression of the ECV304 cell line: implications for macular degeneration. *Clin Exp Immunol* 2000;121:458-65.
- 5 Challa TA, Criswell MM, Davis RP, et al. Intravitreal triamcinolone acetonide inhibits choroidal neovascularization in a laser-treated rat model. *Arch Ophthalmol* 2001;119:399-404.
- 6 Pierfold P, Gyory J, Hunyor A, et al. Exudative macular degeneration and intravitreal triamcinolone. A pilot study. *Aust NZ J Ophthalmol* 1995;23:293-8.
- 7 Challa JK, Gillies MC, Pierfold PL, et al. Exudative macular degeneration and intravitreal triamcinolone: 18 month follow up. *Aust NZ J Ophthalmol* 1998;26:277-81.
- 8 Davis R, Challa T, Pratt L, et al. Intravitreal triamcinolone acetonide in exudative macular degeneration. *Retina* 2000;20:244-50.
- 9 Wingate RJ, Beaumont PE. Intravitreal triamcinolone and elevated intraocular pressure. *Aust NZ J Ophthalmol* 1999;27:431-2.